## **Endovascular Aneurysm Repair – EVAR**

## Correcção Endovascular de Aneurisma da Aorta - EVAR



Joel SOUSA⊠1, Armando MANSILHA1,2

Acta Med Port 2019 Apr;32(4):321-321 • https://doi.org/10.20344/amp.10597

**Keywords:** Aortic Aneurysm, Abdominal; Endovascular Procedures; Stents **Palavras-chave:** Aneurisma da Aorta Abdominal; Procedimentos Endovasculares; Stent

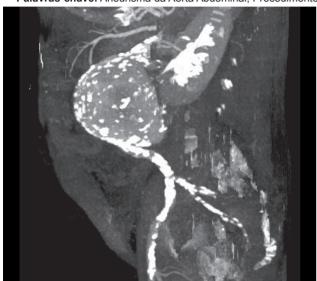

Figure 1 – Pre-operative CTA reconstruction of an 83mm infra-renal abdominal aortic aneurysm.

A 79-year-old male patient with multiple cardiovascular comorbidities was admitted due to abdominal pain. Computed tomography angiography (CTA) revealed an infrarenal abdominal aortic aneurysm with 83 mm of diameter (Fig. 1). Fracture of the aneurysm's parietal calcification suggesting impending rupture was noted, and surgery was planned. An endovascular aneurysm repair was performed, using a bifurcated graft with suprarenal stent fixation. On completion of angiography, the calcified boundaries of the aneurysmal sac are visible, but flow is seen only inside the implanted graft, confirming proper aneurysm exclusion.

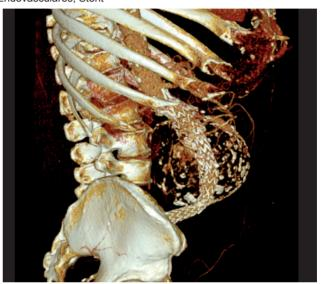

Figure 2 – Post-operative CTA reconstruction. The calcified boundaries of the aneurysmal sac are visible, but flow is seen only inside the implanted graft.

Post-operative CTA reconstruction demonstrates similar findings (Fig. 2).

EVAR has revolutionized aortic aneurysm treatment, particularly in the emergency setting, where it has been associated with an early survival benefit. This technique consists of the percutaneous implantation of a stent graft inside the aorta, with proximal and distal fixation on healthy arterial segments. When properly implanted, blood flows exclusively inside the graft, de-pressurizing the aneurysm sac, and avoiding rupture. The image is therefore extremely informative, as it clearly illustrates this technique.

PROTECTION OF HUMANS AND ANIMALS: The authors declare that the procedures were followed according to the regulations established by the Clinical Research and Ethics Committee and to the Helsinki Declaration of the World Medical Association.

DATA CONFIDENTIALITY: The authors declare having followed the protocols in use at their working center regarding patients' data publication.

INFORMED CONSENT: Obtained

CONFLICTS OF INTEREST: All authors report no conflict of interest.

FUNDING SOURCES: This research received no specific grant from any funding agency in the public, commercial, or not-for-profit sectors.

## **REFERENCES**

- 1. Sousa J, Brandao D, Barreto P, Ferreira J, Almeida Lopes J, Mansilha A. Tratamento Endovascular do Aneurisma da Aorta Abdominal por Via Percutânea e Anestesia Local One Day Surgery. Acta Med Port. 2016;29:381-8.
- 2. Volodos NL, Karpovich IP, Troyan VI, Kalashnikova YuV, Shekhanin VE, Ternyuk NE, et al. Clinical experience of the use of self-fixing synthetic prostheses for remote endoprosthetics of the thoracic and the abdominal a
- 3. Patel R, Sweeting MJ, Powell JT, Greenhalgh RM, investigators Et. Endovascular versus open repair of abdominal aortic aneurysm in 15-years' follow-up of the UK endovascular aneurysm repair trial 1 (EVAR trial 1): a randomised controlled trial. Lancet. 2016;388:2366-74.

Recebido: 01 de abril de 2018 - Aceite: 20 de setembro de 2018 | Copyright © Ordem dos Médicos 2019



<sup>1.</sup> Faculty of Medicine. University of Porto. Porto. Portugal.

<sup>2.</sup> Department of Angiology and Vascular Surgery. Hospital de S. João. Porto. Portugal.

 $<sup>\</sup> oxdots$  Autor correspondente: Joel Sousa. joelferreirasousa@gmail.com