**Figura 1.** Tumefação violácea occipital



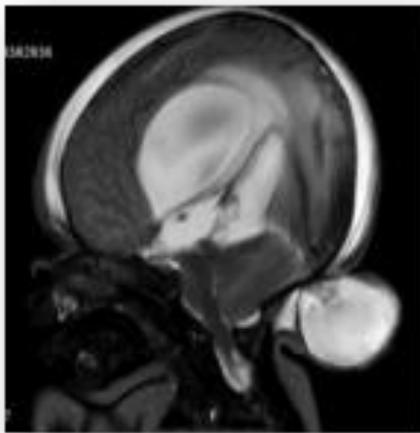

**Figura 2.** RMN – Crânio com encefalomeningocelo



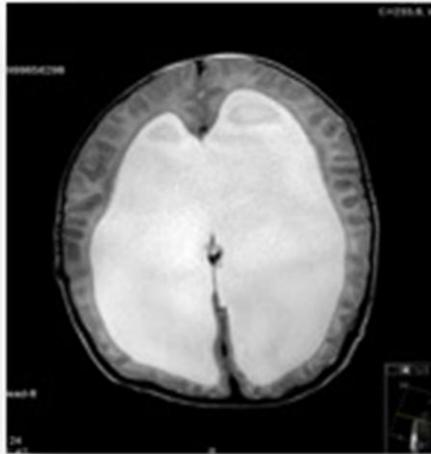

**Figura 3. RMN – CE – Hidrocefalia**